# Ishak/METAVIR

Objetivo: Avaliar grau histológico de fibrose hepática

Variáveis: extensão da fibrose

Cálculo e interpretação:

Appearance	Ishak stage: categorical description	Ishak	Metavir
	 No fibrosis (normal)	0	F0
	 Fibrosis expansion of some portal areas ± short fibrous septa	1	F1
	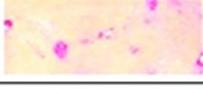 Fibrosis expansion of portal areas ± short fibrous septa	2	F2
	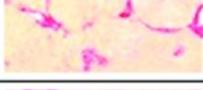 Fibrosis expansion of most portal areas with occasional portal to portal (P-P) bridging	3	
	 Fibrosis expansion of portal areas with marked portal to portal (P-P) bridging as well as portal to central (P-C)	4	F3
	 Marked bridging (P-P and / or P-C) with occasional nodules (incomplete cirrhosis)	5	
	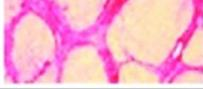 Cirrhosis, probable or definite	6	F4

Fonte: Carmen FB, Raluca P, Laura T, Anca B. Can we replace liver biopsy with non-invasive procedures?  
In: Liver Biopsy, Dr Hirokazu Takahashi (Ed.). InTech, doi 10.5772/19527 (2011).